Original article

Epileptic Disord 2019; 21 (5): 411-24

Multimodal assessment of language and memory reorganization: a proof of concept in two patients with drug-resistant temporal lobe epilepsy

Elise Roger¹, Cédric Pichat¹, Félix Renard², Emilie Cousin¹, Marcela Perrone-Bertolotti¹, Pascal Hot³, Lorella Minotti⁴, Anne-Sophie Job⁴, Philippe Kahane⁴, Agnes Trebuchon^{5,6}, Alexandre Krainik², Monica Baciu¹

¹ Univ. Grenoble Alpes, CNRS LPNC UMR 5105, Grenoble

² Univ. Grenoble Alpes, Grenoble Institute of Neuroscience Team "Neuroimagerie

fonctionnelle et perfusion cérébrale" & UMS IRMaGe CHU Grenoble

³ Univ. Grenoble Alpes, Univ. Savoie Mont-Blanc, Chambéry

⁴ Univ. Grenoble Alpes, Grenoble Institute of Neuroscience Team "Synchronisation et modulation des réseaux neuronaux dans l'épilepsie" & Neurology Department, Grenoble

⁵ Aix-Marseille Université, Institut des Neurosciences des Systèmes, Marseille

⁶ APHM, Hôpital de la Timone, Service de Neurophysiologie Clinique, Marseille, France

Received December 21, 2018; Accepted July 20, 2019

ABSTRACT – Aims. We report two patients suffering from drug-resistant temporal lobe epilepsy to show how their neuroplasticity can be apprehended using a multimodal, integrative and clinically relevant approach. *Methods.* This is a proof of concept based on using multimodal data including: (1) white matter structural connectivity (DTI) of the main tracts involved in language and memory; (2) neurophysiological biomarkers (fMRI-BOLD signal and LI lateralization indices); and (3) cognitive scores as measured during the neuropsychological assessment. We characterized tri-modal data for each patient using a descriptive integrative approach, in terms of reorganization and by comparing with a group of healthy participants.

Conclusion. This proof of concept suggests that the inclusion of multimodal data in clinical studies is currently a major challenge. Since the various datasets obtained from MRI neuroimaging and cognitive scores are probably interrelated, it is important to go beyond the mono-modal approach and move towards greater integration of several multimodal data. Multimodal integration of anatomical, functional, and cognitive data facilitates the identification of comprehensive neurocognitive patterns in

Correspondence:

Monica Baciu Laboratoire de psychologie et neurocognition, UMR CNRS 5105, Université Grenoble Alpes BP 47 38040 Grenoble Cedex 09, France <monica.baciu@univ-grenoble-alpes.fr> epileptic patients, thus enabling clinicians to differentiate between reorganization profiles and help to predict post-surgical outcomes for curative neurosurgery.

Key words: temporal lobe epilepsy, DTI, fMRI, language, memory

Temporal lobe epilepsy (TLE) accounts for 70-80% of epilepsy cases in adults (Jaimes-Bautista *et al.*, 2015). The underlying dysfunction (epileptogenic zone [EZ]), which is located in the temporal lobe, induces language and memory reorganization of the cerebral networks that are associated with varying degrees of cognitive efficiency (see Roger *et al.* [2018] for a review). Around 35% of TLE patients are refractory to antiepileptic drugs (*i.e.* drug-resistant), and curative neurosurgery remains, in this case, the only therapy capable of stopping seizures (Harroud *et al.*, 2012). Given the reorganization of language and memory functioning related to recurrent seizures, the mapping of functional networks is an essential step in the presurgical phase (Hamberger, 2007).

fMRI studies have shown that TLE patients exhibit atypical language representations at either interhemispheric or intra-hemispheric level, mainly resulting from: (a) inter-hemispheric displacement accompanied by involvement of the non-dominant hemisphere; (b) cross-lateralized distribution with a partial shift of eloquent regions to the right hemisphere; and (c) intra-hemispheric reorganization of networks extending beyond the classic eloquent regions of the dominant hemisphere, accompanied by the recruitment of non-traditional language regions (see Baciu and Perrone-Bertolotti [2015] for a more detailed review of these patterns). The functional reorganization of the memory processes in TLE is more difficult to assess owing to its widely distributed representation in the brain (Mosca et al., 2014). Bilateral temporal regions (medial and lateral), among others, are involved in the encoding and retrieval memory processes (Eliassen et al., 2008, 2012). Some variations on the functional activations of these regions, depending on the modality involved (verbal, non-verbal) for instance, complicate the reorganization assessment at the hemispheric level alone. Moreover, some regions thought to be essential in the memory functioning are specifically impacted in TLE. TLE is very often accompanied by hippocampal sclerosis, and given the key role of this medial region in episodic encoding and recollection (Simons and Spiers, 2003), it may be expected that memory is impaired in these patients (Binder et al., 2008). However, the fact that some hippocampal sclerosis patients do not exhibit memory deficits suggests that in TLE patients, memory may depend on other regions and on complex reorganization patterns.

Our understanding of epilepsy has significantly increased in recent years (Kramer and Cash, 2012; Stam

and van Straaten, 2012; Engel, 2013; Jiruska and De Curtis, 2014) due to the development of structural connectivity methods (Diehl et al., 2008; Braakman et al., 2012; Dinkelacker et al., 2016). Magnetic resonance diffusion tensor imaging (DTI) in epileptic patients compared to non-epileptic subjects has revealed diffuse white-matter (WM) changes in multiple bundles, including the commissural fibers and those located at a distance from the EZ (Arfanakis et al., 2002; Concha et al., 2005, 2010; van Eijsden et al., 2011). Duffau and colleagues (Duffau et al., 2014) have demonstrated, using WM direct electrical stimulation, the crucial part played by subcortical pathways in the neural circuitry involved in cognition. The authors underscored the core role of subcortical connectivity in shaping cortical reorganization following perturbations of cognitive functions, and focal epilepsy - classically described as a cortical disease - has emerged as a pathology of networks (Kramer and Cash, 2012; Stam and van Straaten, 2012; Engel, 2013).

Patients with TLE present disorganization of both language and memory bundles (for a review, see McDonald et al. [2008]; Rodríguez-Cruces and Concha, 2015), as language and memory networks converge towards integrative hubs that mainly stem from the left temporal lobe (Mesulam, 2000; Holland and Lambon Ralph, 2010; Battaglia et al., 2011; Guo et al., 2013). Several studies have evaluated the correlation between various anatomical, functional and cognitive parameters to describe modifications occurring in TLE patients. For example, Kucukboyaci and colleagues investigated the relationships between DTI and volumetric MRI on one hand and performance deficits in a naming task in TLE patients on the other. The authors suggest that neither cortical thickness nor grey or white matter contrast in fronto-temporal regions fully account for behavioural performance. On the contrary, WM diffusion parameters were strongly correlated with performance, even after controlling for hippocampal volume (Kucukboyaci et al., 2014). In the same vein, James and collaborators (James et al., 2015) observed significant correlations between functional lateralization indices for language representation, as assessed with fMRI, and structural connectivity asymmetry indices calculated using parameters derived from DTI. Thus, to obtain a complete neurocognitive picture, a multimodal approach based on multiple datasets reflecting brain activation, cerebral structure, and cognitive performance appears essential. In addition, given the importance of the WM integrity in

cerebral functioning, a complete cortical and subcortical mapping in TLE patients could be routinely used to guide decisions about neurosurgery (*e.g.* the extent of the cortical resection), as well as to reduce the risk of language and/or memory impairment following the resection.

In the present study, we applied this multimodal approach to report two cases of TLE patients who underwent DTI, fMRI, and neuropsychological assessments. The data from these assessments were interpreted in an integrative fashion and were compared to those obtained from a group of healthy individuals. Our aim was to describe the relationships between WM bundle microstructure, brain activity for a language-memory task, and cognitive performance for language and memory in particular. DTI allowed to measure fractional anisotropy (FA) extracted from the main intra- and inter-hemispheric WM bundles involved in language and memory. Functional activity for language was assessed via a naming task that is part of a standard fMRI protocol at the University Hospital Centre of Grenoble (NEREC protocol) (Perrone-Bertolotti et al., 2015). Lateralization indices on frontal activations were then computed to gain insight into hemispheric specialization for language. DTI and fMRI data for patients were interpreted based on cognitive scores for language and memory, with a view to measuring the efficiency of reorganization patterns. The two cases we present here are of interest for two main reasons: (1) they underscore the importance of factoring in inter-subject variability and more informative descriptions of neurocognitive functioning, regardless of the similarity of the EZ locations; (2) both cases emphasize the importance of taking into account structural connectivity in order to generate comprehensive neurocognitive profiles.

Material and methods

Participants

Control group

Twelve healthy volunteers (mean age: 23.92; SD: 2.02; nine females) were included in the study. All participants were native French speakers, had normal or corrected-to-normal vision, were right-handed (Edinburgh Handedness Inventory [Oldfield, 1971]), and reported no neurological or psychiatric disorders. Participants (controls and two patients) provided written informed consent to participate in the study, which was approved by the local ethics committee (CPP: 09-CHUG-14/ANSM [ID RCB] 2009-A00632-55).

Patients

Two patients with the same presumed localization of the epileptogenic zone (drug-resistant mesial temporal lobe epilepsy) were included in the study. They also matched in structural lesions (hippocampal sclerosis [HS] and temporo-polar blurring phenomenon), age at onset/frequency of seizures as well as for the number of daily-taken antiepileptic drugs. There were, however, differences between the two patients, in particular, regarding manual laterality and duration of the disease. The details of the clinical features presented by these patients are shown in *table 1*.

Experimental evaluation

Both Patient 1 and 2 underwent neuropsychological, DTI, and fMRI examinations, whereas the control group underwent fMRI and DTI examinations only. For both groups, functional MRI and DTI were performed using a whole-body 3T MR scanner (Philips Achieva) with 40 mT/m gradient strength. The different acquisition parameters and the neuropsychological tests used are shown in *table 2*.

Regarding the fMRI paradigm, we applied the NEREC protocol (Naming Encoding RECognition (Perrone-Bertolotti *et al.*, 2015), which is a two-inone inter-mixed language-and-memory protocol. We specifically used the naming task (based on the DO80 database, a French equivalent of the Boston Naming Test) because of its ability to map basic language skills needed on everyday life (lexical retrieval and generation). For a more complete description of the task and its design paradigm, refer to Perrone-Bertolotti *et al.* [2015].

Data processing

Neuropsychological scores

We mainly focused on the scores obtained for language and memory tasks. Each score was standardized via a statistical comparison with the normative sample (matched by age, gender, and education) specific to each of the validated neuropsychological tests that we used in this study. Standardized scores were indicated in percentile rank (ct) or in standard deviation to the norm (σ). In agreement with clinical practice and a tolerance threshold at $p \leq 0.05$, a normative score equal to or less than 5ct or -1.65 σ was considered as pathological.

DTI data analysis

The DICOM raw data for each DTI acquisition was converted to the NIFTI format using the dcm2niix toolbox v1.0.20170429, before being concatenated and pre-processed via the Diffusionist software tool

		Patient 1 (P1)	Patient 2 (P2)
Demographic information	Gender	Female	Female
	Age	52	23
	Manual laterality	Left-handed (Edinburgh handedness quotient = - 40%)	Right-handed (Edinburgh handedness quotient = + 90%)
	Education	High school diploma	High school diploma
	Profession	Hospital staff member	-
Epilepsy medical history	Type of epilepsy	DR-TLE	DR-TLE
	Age of diagnosis	15 years	11 years
	Epilepsy duration	37 years	12 years
	Seizures frequency	15 per month	15 per month
	Caracteristics	Diurnal and last 1-2 minutes	Diurnal and last 1-2 minutes
	Seizures semiology (ictal events)	Facial expression becomes more austere followed by a fixed gaze, clenched jaw, automatic gestures and contraction of the mouth to the right	Cephalic hypotonia, automatic gestures of hands, swallowing and abnormal transient posture of the right upper limb
	Semiology post-ictal	Language dysfunction lasting 5-10 minutes	Aphasic disorders generally occur
	Number of AEDs	4	4
Neuroimaging data	18F-FDG PET scan	Significant hypo-metabolism of the left temporo-polar region	Hypo-metabolism of the left medial temporal lobe
	MRI (T1)	Slight asymmetry and blurring of the temporal polar region, accompanied by a left hippocampal hyposignal suggesting the presence of hippocampal sclerosis	Temporo-polar blurring accompanied by left hippocampal sclerosis
	Video-EEG recordings	Electrical activity was generally normal in the inter-critical phases despite a more irregular rhythm at a left temporal level (T3-T5 and FT9 electrodes)	Slow anomalies within temporo-frontal regions
Medical conclusion		The neurological examination and clinical imaging suggest that the seizures originate from the left mesial temporal region	The neurological examination and clinical imaging suggest that the seizures originate from the left mesial temporal region, with a rapid propagation to the pre-central and anterior frontal regions

Table 1. Clinical picture of the two DR-TLE patients (Patient 1 and 2). Demographic, clinical and neuroimaging data/conclusions of the different examinations are presented.

Table 2.Neuropsychological tests and MRI acquisition parameters used. Standardized tests used to evaluate cognition (including language and
memory), as well as the acquisition parameters of the DTI-MRI and fMRI sequences, are detailed.

		:	Multimodal data	ta		
	Neuropsych	Neuropsychological testing	MR-DTI (stru	MR-DTI (structural connectivity)	task-fM	task-fMRI (Naming)
ğ	WAIS-IV (Wechsler, 2011)	Verbal Comprehension Index (VCI)	Sequences	EPI diffusion tensor sequences	Sequences	gradient-echo/T2* weighted EPI
		Perceptual Reasoning Index (PRI)		whole brain		whole brain
Memory	WMS-IV (Wechsler, 2012)	Auditory Memory Index (AMI)	Voxel size:	2 x 2 x 2 mm	voxel size:	2.75 x 2.75 x 3.5 mm
		Visual Memory Index (VMI)	Slice thickness:	128 x 126 of 2 mm and no gap	slice thickness:	44 adjacent axial slices of 3.5 mm
		Immediate Memory Index (IMI)	IE:	67.2 ms	TE	30 ms
		Delayed Memory Index (DMI)	TR:	14000ms	TR:	2.5 sec
Language	WAIS-IV (Wechsler, 2011)	Vocabulary subtest	EPI factor:	63	Flip angle:	77°
	(Deloche & Hannequin, Object naming DO80 1997)	Object naming DO80	Field of view:	256 mm	Field of view:	88 x 85 pixels
	(Cardebat, et al., 1989)	Phonological and semantic fluency	b value:	1500sec / mm2		
Executive	(Wechsler, 2011)	Verbal working memory	Directions:	60	High resolution anatomical T1	omical T1
	(Wechsler, 2012)	Visuo-spatial working memory	Total duration:	18'56"	Field of view:	256 x 224 x 175.36
	(Godefroy & GREFEX, 2008)	Trail Making Test			Acquisition matrix:	192 x 132
		Stroop test			Resolution:	0.889 x 0.889 x 1.37

(Boisgontier et al., 2009; Delouche et al., 2016), running on Linux and based on FSL v5.0 (FMRIB Software Library v5.0, Oxford UK) (Smith et al., 2004; Woolrich et al., 2009) and DTK v0.6.4 (Diffusion ToolKit, Wang and Wedeen, Trackvis.org, Martinos Centre for Biomedical Imaging, Massachusetts General Hospital) scripts. In a first step, the concatenated data was corrected (Eddy current correction; realignment). The brain extraction for each subject was then performed (Bet brain extraction: binary mask of the brain without scalp). Diffusion tensors were estimated using the DTK method. The tensors were spectrally decomposed in order to obtain the eigenvalues (λ 1, λ 2, λ 3) and eigenvectors (e1, e2, e3). Fractional anisotropy (FA) maps of all participants (patients and controls) were then extracted and standardized on an MNI (Montreal Neurological Institute) template using the non-linear image registration tool FNIRT (Non-linear Registration Tool, Andersson, Jenkinson, Smith, 2010). Our aim was to assess possible changes in WM at (a) the intra-hemispheric level by measuring the FA of the following fascicules of interest (FOIs): inferior longitudinal (ILF), inferior fronto-occipital (IFOF), superior longitudinal (SLF), arcuate (Arc), uncinate (Unc), cingulum (Cing) and fornix (Fox); and (b) the inter-hemispheric level, by considering the WM fibres associated with the following sub-regions of the corpus callosum (CC): genu (GCC), body (BCC) and splenium (SCC). The FOIs were delineated using the JHU ICBM-DTI-81 (Mori et al., 2005) and Catani (Catani and Thiebaut de Schotten, 2008) atlases implemented in Diffusionist. The mean FA values from these FOIs were then extracted for the patients and the control group. For each FOI, we compared the mean FA values of each of our two patients (independently) with the control group, based on modified Crawford t test (t'), using Singlims software (Crawford and Howell, 1998; Crawford and Garthwaite, 2002). The threshold was set at p < 0.05. The t' values and associated probability were indicated. A complete table of the mean FA values obtained for Patient 1 and 2 and healthy subjects is available in the additional material section (supplementary table 1).

Functional MRI data analysis

SPM12 (www.fil.ion.ucl.ac.uk/spm) implemented in MATLAB 2015b (Mathworks Inc., Natick, MA, USA) was used to analyse fMRI data. Following pre-processing of the functional MR images, the volumes were timecorrected using the 22nd slice as a reference to correct artefacts that had occurred during the time elapsed between each instance of slice acquisition. All of the volumes were then realigned to correct for head motion, using a rigid body transformation. T1-weighted anatomical volume was co-registered to mean images created by the realignment procedure and was normalized within the MNI space. Anatomical normalization parameters were used for the normalization of functional volumes. Each functional volume was smoothed using a Gaussian kernel of 8 mm FWHM (full width at half maximum). A time series for each voxel was then high-pass filtered (1/128-Hz cutoff) to remove low-frequency noise and signal drift. Statistical analyses were then performed using the preprocessed data - initially at an individual level. For each participant, we modelled two regressors of interest (task/naming and control/rest) as a box-car function convolved with a canonical hemodynamic response. Movement parameters derived from the previously mentioned realignment correction were entered in the design matrix as six additional regressors of no interest. Subsequently, for the control group, a statistical analysis at a group level (n=12) was performed, using a one-sample t-test (k > 5; p < 0.05 FWE corrected; t = 6.5) to assess activation for the main group-related contrast (task vs. control). Activated regions were identified and labelled via a macroscopic parcellation of the MNI single subject reference brain (Tzourio-Mazover et al., 2017). A table of the activation peaks obtained during the naming task by Patient 1 and 2 and healthy subjects is available in the additional material section (supplementary table 2).

Based on fMRI activation of the frontal region, we generated frontal lateralization indices (LI) using the LI-tool (Wilke and Lidzba, 2007; Alary et al., 2013) implemented in the SPM12 toolbox. As previously noted, this tool calculates typical lateralization indices based on left and right hemisphere activation (Baciu et al., 2005; Seghier, 2008). LI calculation was based on the number of activated voxels at a regional level, given that this method seems to be slightly less vulnerable to statistical outliers (Wilke and Lidzba, 2007). We focused the LI calculation on the frontal regions owing to the very high level of congruence with the Wada lateralization test, which is traditionally used to indicate global hemispheric specialization for language (Lehéricy et al., 2000). For these purposes we used a mask based on symmetrical left-right anatomical frontal regions (Tzourio-Mazoyer et al., 2017). We then calculated frontal LIs for each patient and for the control group.

Results

Patient 1

fMRI results for hemispheric specialization

for language

At $p < 0.05_{\text{corrected}}$ (t ≥ 6.5 and k > 5) threshold, Patient 1 frontal LI was -0.412, suggesting a right hemisphere specialization for naming; whereas the controls were

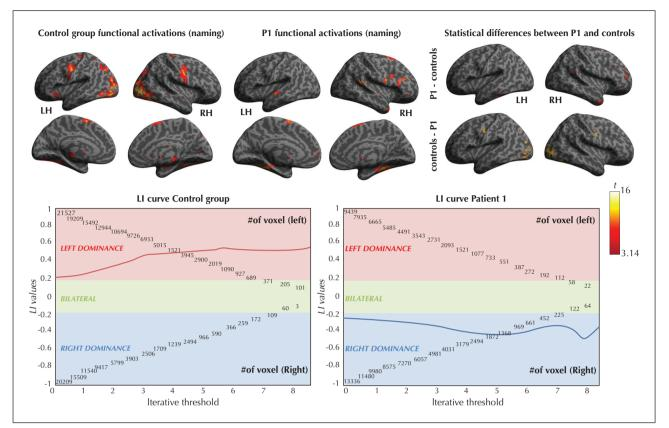

Figure 1. fMRI activations and lateralization indices (LI) for Patient 1 and controls. (A) Picture naming fMRI activation maps of controls, Patient 1, and Patient 1 *versus* controls (statistical differences). Activation maps were presented at p < 0.05-corrected thresholds. (B) Lateralization indices (LI) for Patient 1 and the control group, based on t values (iterations). LI was computed on the basis of the number of activated voxels in the frontal region, reflecting the hemispheric specialization for language; the LI-tool implemented in SPM was used. In each graph, the red area indicates positive LI (from +0.2 to +1) and left hemispheric specialization, whereas the blue area indicates bilateral representation of language. The calculation of LI was based on the method described by Seghier (Baciu *et al.*, 2005; Seghier, 2008).

left-hemisphere lateralized (see *figure 1* for the functional activation maps and *supplementary table 1* in the supplementary material section; Seghier [2008]).

DTI results

At $p \le 0.05$, the FA of a series of WM bundles was significantly lower in Patient 1 relative to the controls (see *figure 2* and *supplementary table 2* in the supplementary material section). On the left side, the altered intra-hemispheric fascicles were the ILF (t'(12) = -2.169, p = .03), the Unc (t'(12) = -1.778, p < 0.05), and the Fox (t'(12) = -1.801, p < 0.05); and on the right, the Unc (t'(12) = -1.922, p = 0.04). No inter-hemispherical differences were observed in the corpus callosum (t'(12) = -0.18, p = 0.4).

Cognitive scores

Patient 1 showed normal performance for verbal and memory tests. However, when faced with heightened

demands in executive skills for memory tasks (working memory essentially), Patient 1's performance was deficient (WM index < 1ct). The deficits of Patient 1 mainly occurred in the realm of executive functioning (*figure 2*).

The multimodal results for this patient are summarised in *figure 2*.

Patient 2

fMRI results for hemispheric specialization

for language

At $p < 0.05_{\text{corrected}}$ (t ≥ 6.5 and k > 5), frontal LI in Patient 2 was 0.165 (compared to the controls who were lefthemisphere lateralized), suggesting a bilateral frontal representation of language for Patient 2 (see *figure 3* for the functional activation maps and *supplementary table 2* in the supplementary material section; Binder *et al.* [1996], Seghier [2008]).

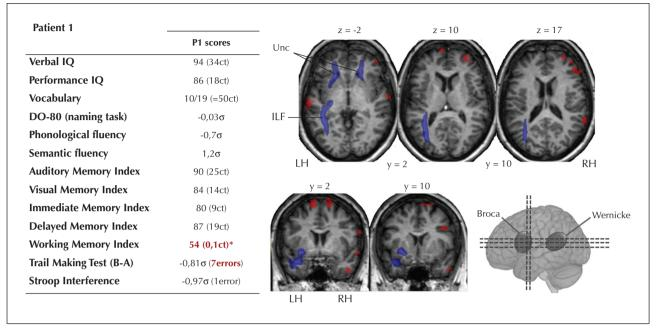

Figure 2. Multimodal data obtained in Patient 1. Cognitive scores, functional activation (projected in red on the anatomical normalized image for Patient 1, p _{FWE corrected}) and impaired white matter bundles based on the FA values (projected in blue) are represented. Regarding neuropsychological results, raw data as well as standardized scores (in brackets), are indicated. Pathological scores are highlighted in bold and red and correspond to a *p* value \leq 0.05. ILF: inferior longitudinal fasciculus; Unc: uncinate fasciculus; ct: percentile rank; σ : standard deviation to the norm.

DTI results

Multiple WM bundles (see *figure 4* and *supplementary table 2* in the supplementary material section) exhibited significantly lower FA values ($p \le 0.05$) for Patient 2, compared to the control group. Patient 2 had significantly lower FA for the: left Unc (t'(12) = -1.671, p < 0.05); right Arc (t'(12) = -3.431, p < 0.05); and for the BCC (t '(12) = -1.922, p < 0.05), compared to the controls.

Cognitive scores

As can be seen in *figure 4*, Patient 2 had normal results for memory tests for both verbal and non-verbal material. As for language, despite Patient 2's normal scores for verbal comprehension and vocabulary, the scores were pathological for tests involving phonological and lexico-semantic processes (phonological fluency = -1,86 σ ; object naming = -1,65 σ).

The multimodal results obtained for this patient are summarised in *figure 4*.

Discussion

In this study, we describe two cases of TLE from a multimodal standpoint, with a view to determining the value of using multiple methods concomitantly. We first discuss the relationship between structural connectivity and lateralization of frontal activations that is revealed by picture naming. Then, we discuss possible links between functional/structural connectivity and cognitive performance.

As for Patients 1 and 2, about 30% of patients with focal and drug-resistant epilepsy exhibit atypical organization for language (e.g. partial or complete right hemispheric shift; Baciu and Perrone-Bertolotti [2015]) and verbal memory [Golby et al., 2002; Richardson et al., 2004]). The fact that this incidence is twice as much as observed in healthy subjects suggests that functional reorganization is induced by epilepsy (Baciu and Perrone-Bertolotti, 2015). In multiple studies, a correlation between functional reorganization and structural changes in TLE patients has been observed. For example, Labudda et al. (Labudda et al., 2012) showed that TLE patients with atypical language representation (right hemispheric dominance) exhibit an increased in grey-matter volume of the right temporolateral cortex, relative to TLE patients with typical left hemispheric dominance. Another study (concerning structural connectivity) found strong correlations between functional lateralization indexes obtained with fMRI for language on one hand, and asymmetry indices for structural connectivity on the other (James et al., 2015). Structural connectivity and brain function are closely related (Hervé et al., 2013).

In terms of structural connectivity in general and our study in particular, Patient 1 exhibited predominant

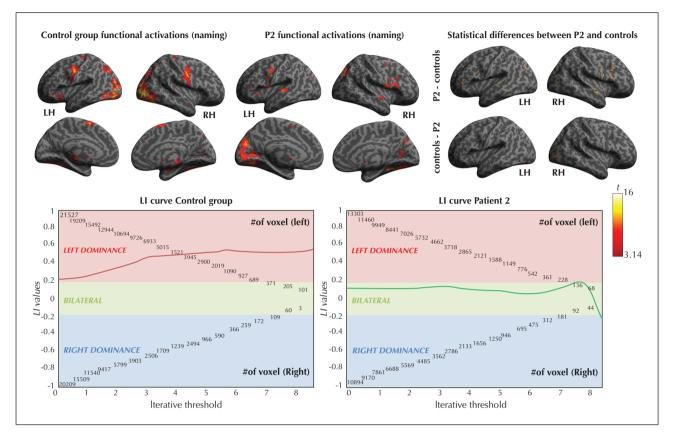

Figure 3. fMRI activations and lateralization indices (LI) for Patient 2 and controls. (A) Picture naming fMRI activation maps of controls, Patient 2, and Patient 2 versus controls (statistical differences). Activation maps were presented at p < 0.05-corrected thresholds. (B) Lateralization indices (LI) for Patient 2 and the control group, based on t values (iterations). LI was computed on the basis of the number of activated voxels in the frontal region, reflecting the hemispheric specialization for language; the LI-tool implemented in SPM was used. For each graph, the red region indicates positive LI (from +0.2 to +1) and left hemispheric specialization; the blue region indicates negative LI (from -0.2 to -1) and right hemispheric specialization; the green region indicates LI between -0.2 and +0.2 and bilateral representation of language. The calculation of LI is based on the method described by Seghier (Baciu *et al.*, 2005; Seghier, 2008).

left hemispheric impairment of multiple WM bundles (left Unc, ILF and Fox). This anatomical asymmetry, which is detrimental to the left hemispheric bundles, may be related to atypical representation (*i.e.* right hemisphere) of language, both probably accompanied by severe, chronic and (thus) untreatable epileptic seizures. However, other factors unrelated to epilepsy may explain the right hemispheric dominance of language in Patient 1, who was left-handed. In this regard, Mazoyer et al. (2014) found that 0.6% of the general population with right hemispheric dominance for language are left-handed. However, this category relates solely to strongly left-handed individuals, which Patient 1 was not (her Edinburgh quotient was -40%). In fact, more than 80% of left-handed individuals exhibit either left hemispheric lateralization (Szaflarski et al., 2012) or bilateral representation of language production.

Regarding Patient 2 (and unlike Patient 1), there was no significant anatomical asymmetry of WM

bundles, given that impairment was observed in only one fascicle each in the left (Unc) and right (Arc) hemispheres. Interestingly, the body of corpus callosum (BCC) that links homologous pre-central areas was impaired in Patient 2. Given that the corpus callosum could play a more inhibiting role than a facilitator in the transfer of information between hemispheres (Levitan and Reggia, 2000; van der Knaap and van der Ham, 2011), its impairment may explain the bilateral frontal activation for language observed in this patient. This bilateral representation might be induced by reduced transcallosal inhibition between the frontal areas (Baciu and Perrone-Bertolotti, 2015). But here too, these explanatory hypotheses should be regarded as tentative only, given that this atypical pattern of language organization is not specific to epilepsy, but can also occur in healthy individuals ("ambilateral" or "symmetrical" pattern [Hervé et al., 2013; Mazoyer et al., 2014]). However, Patient 2 is strongly righthanded (Edinburgh quotient = +90%) and the majority

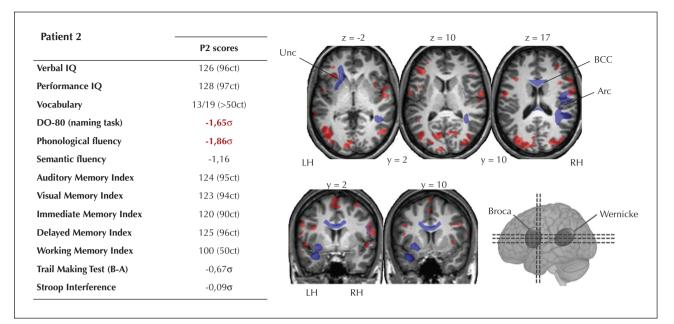

Figure 4. Multimodal data for Patient 2. Cognitive scores, functional activation (projected in red on the anatomical normalized image for Patient 2; p _{FWE corrected}) and impaired white matter bundles based on the FA values (projected in blue) are represented. Regarding neuropsychological results, raw data as well as standardized scores (in brackets) are indicated. Pathological scores are highlighted in bold and red and correspond to a value of $p \le 0.05$. Unc: uncinate fasciculus; BCC: body of the corpus callosum; Arc: arcuate fasciculus; ct: percentile rank; σ : standard deviation to the norm.

(95%; (Mazoyer *et al.*, 2014) of right-handers exhibit typical left hemispheric lateralization for language. We therefore hypothesize that the bilateral functional representation in Patient 2 may be consecutive to epilepsy.

As for the correlation between anatomo-functional reorganization patterns and cognitive performance in TLE patients, it has been found that (1) diminished cognitive performance is ascribable to atypical functional organization of language (Bonelli *et al.*, 2011); and (2) the integrity of subcortical microstructures correlates strongly with performance (Kucukboyaci *et al.*, 2014). In addition, there is now a significant body of evidence indicating a strong correlation between subcortical microstructure and cognitive scores (*e.g.* as observed in normal aging [Madden *et al.*, 2009], Parkinson's disease [Zheng *et al.*, 2014], and bipolar disorders [Oertel-Knöchel *et al.*, 2014]).

In our study, the changes in Patient 1's WM bundles mainly relate to memory function (bilateral Unc, left ILF and Fox). In TLE patients, the integrity of the left Unc usually correlates with verbal memory performance (Diehl *et al.*, 2008), whereas left ILF and Fox correlate with immediate and delayed memory (Riley *et al.*, 2010). However, even though Patient 1's memory scores are non-pathological, they are below average. We therefore hypothesize that in Patient 1, the degree of subcortical injury and the intensity of neuropsychological deficit may exist on a continuum

and that this patient's WM bundle impairment may not have been severe enough to provoke a major cognitive disorder. Cognitive deficits in TLE patients are mild to moderate as a rule and are likely to result from a steady process of anatomical-functional reorganization extending over a number of years - a process that is in turn related to the chronicity of epilepsy (Keller et al., 2012). In Patient 1, this phenomenon may be attributable to the fact that she compensated for her cognitive deficit (mainly during verbal memory tasks) by recruiting right-hemisphere areas. In addition, Patient 1 had clearly pathological scores on the working memory test involving more robust executive components, since working memory entails mental manipulation of the material to be memorized (Baddeley, 2003). Moreover, the neuropsychological assessment of Patient 1 mainly revealed executive abnormalities (tendency to persevere, lack of mental flexibility). In that respect, Patient 1's pattern of cognitive performance could mainly be attributable to the impairment of bilateral frontal sub-cortical WM bundles.

The main deficit observed in Patient 2 is related to phonological and lexico-semantic processing. Such language impairments may be induced by a decline of executive functions, among other factors (Baciu *et al.*, 2016). However, this type of decline is unlikely to be the cause of Patient 2's cognitive deficits, given that her executive performance was not pathological.

Moreover, although phonological fluency engages executive functioning (Shao et al., 2014), naming mainly entails lexical access and lexico-semantic representations (Baciu et al., 2016). Patient 2's speech language assessment revealed lexical and phonological deficits (production without comprehension disorder [Tran, 2007]), mainly characterized by a lexical access deficit. This was a not insignificant impairment for Patient 2, given that she complained of its impact on her daily life (difficulty in finding words in conversations: the tip of the tongue phenomenon). Patient 2's pathologies may instead be attributable to the atrophy and blurring of the left temporopolar region that was revealed by MRI. This concept is supported by the fact that the temporal pole is regarded as a central hub of multiple networks involved in language (Mesulam, 2000), particularly when it comes to accessing verbal labels (Grabowski et al., 2001). Thus atrophy and blurring of the temporal pole can accompany lexicalaccess deficits (Olofsson et al., 2013). This observed cognitive pattern is also consistent with the structural connectivity findings for Patient 2, given that she exhibited isolated impairment of the left uncinate bundle, which links the orbitofrontal region to the temporal pole. The cognitive disorders observed in Patient 2 are probably attributable to the impairment of both cortical and subcortical structures. Patient 2 also exhibited bilateral activation of the regions involved in naming, in general and lexical access in particular. Thus, it appears that this type of bilateral reorganization is inefficient and does not help to maintain normal performance.

Thus, to sum up, the cognitive deficits observed in Patient 1 could be attributable to the impairment of intra-hemispheric WM bundles. The patient exhibited no language deficit but did show atypical functional (re)organization with right hemispheric dominance, which appeared to be cognitively efficient for language. As for Patient 2, the involvement of intra-hemispheric bundles and inter-hemispheric fibres via the corpus callosum may be the cause of her language deficits. In this patient, functional reorganization (bilateral representation) of activation appeared to be cognitively inefficient for language production.

Cases studies provide insight into the richness of neurocognitive functioning based on the kinds of patient particularities that tend to be obscured by results from group studies. However, these studies are in fact very often qualitative and purely descriptive, such as ours, and therefore only allow for the establishment of indirect links. While the different data can be consistent between them, it is important to keep in mind that there are no statistics to show correlations between datasets. In addition, only longitudinal studies may be able to prove that the anatomical-functional reorganization is attributable to epilepsy. The issue of whether an atypical organization is the consequence of epilepsy or whether an atypical organization might predate the onset of epilepsy (or even its cause) remains to be resolved.

It should also be noted that interpreting the results of studies involving patients is often problematic given that, in addition to the inter-individual variability observed in all individuals (such as age, manual laterality, etc.), other factors directly related to pathology (such as location of the EZ, duration of epilepsy, frequency of seizures, etc.) may also need to be factored into the equation. It is important to note that Patient 1 and 2 presented significant differences in terms of age and epilepsy duration (even if the onset of epilepsy was almost the same). These differences could partly explain the results we obtained. Normal aging can modify the structure of the WM and these changes are frequently associated with age-related cognitive changes such as executive functioning (Hirsiger et al., 2017). The age of Patient 1 (52 years) may partly explain the change in FA, especially for left and right Uncinate fascicles (frontal tracts) and a decrease in executive performance. But this factor does not seem necessary and sufficient to explain such a large decline. However, the duration of epilepsy, shorter for Patient 2 (12 years versus 37 years for Patient 1) could be the cause of the non-effective bilateral functional reorganization. Conversely, a longer duration of epilepsy, as for Patient 1, could lead to a more substantial change in anatomical connectivity as well as a switch in the right hemisphere (Powell et al., 2007).

Our study may also be prone to certain methodological biases such as the use of a relatively small normative sample size for MRI - which would need to be increased in order to verify the robustness of the results. In addition, the study was carried out using a naming task for the evaluation of functional activations related to language and memory. While this task has the advantage of being easy to perform in a clinical setting and brings into play both language and memory, it omits factors such as the syntactic features of language. Further studies on other types of tasks would be needed to assess the reliability of results obtained from fMRI, structural connectivity, and cognitive scores. It would also be useful to evaluate anatomo-functional reorganization at a more detailed level from an intrahemispheric or regional standpoint and not only at the hemispheric level, although intra-hemispheric reorganizations are more difficult to identify (Baciu and Perrone-Bertolotti, 2015).

Conclusions

The inclusion of multimodal data in clinical studies is currently a major challenge. Since the various datasets obtained from MRI neuroimaging and cognitive scores are probably interrelated, it is important to go beyond the mono-modal approach and move towards greater integration of several multimodal data. In point of fact, multimodal integration of anatomical, functional and cognitive data facilitates the identification of comprehensive neurocognitive patterns in epilepsy patients, thus enabling clinicians to differentiate between reorganization profiles of greater and lesser robustness for this pathology. This, in turn, would lay the groundwork for major clinical advances such as the identification of functional areas, the prediction of post-surgical outcomes for curative neurosurgery, and projecting the scope of, or optimizing, any rehabilitation that may be necessary - all this with a view to providing more individualized care. \Box

Supplementary data.

Supplementary tables are available on the www.epilepticdisorders.com website.

Disclosures.

None of the authors have any conflict of interest to declare.

Ethical statement.

Participants (controls and two patients) provided written informed consent to participate in the study, which was approved by the local ethics committee (CPP: 09-CHUG-14/ANSM (ID RCB) 2009-A00632-55).

References

Alary M, Delcroix N, Leroux E, *et al*. Functional hemispheric lateralization for language in patients with schizophrenia. *Schizophr Res* 2013; 149: 42-7.

Arfanakis K, Hermann BP, Rogers BP, et al. Diffusion tensor MRI in temporal lobe epilepsy. *Magn Reson Imaging* 2002; 20: 511-9.

Baciu M, Perrone-Bertolotti M. What do patients with epilepsy tell us about language dynamics? A review of fMRI studies. *Rev Neurosci* 2015; 26: 323-41.

Baciu MV, Watson JM, Maccotta L, *et al.* Evaluating functional MRI procedures for assessing hemispheric language dominance in neurosurgical patients. *Neuroradiology* 2005; 47: 835-44.

Baciu M, Boudiaf N, Cousin E, *et al*. Functional MRI evidence for the decline of word retrieval and generation during normal aging. *AGE* 2016; 38: 3.

Baddeley A. Working memory: looking back and looking forward. *Nat Rev Neurosci* 2003; 4: 829.

Battaglia FP, Benchenane K, Sirota A, *et al*. The hippocampus: hub of brain network communication for memory. *Trends Cogn Sci* 2011; 15: 310-8.

Binder JR, Swanson SJ, Hammeke TA, *et al*. Determination of language dominance using functional MRI: a comparison with the Wada test. *Neurology* 1996; 46: 978-84.

Binder JR, Sabsevitz DS, Swanson SJ, *et al*. Use of preoperative functional MRI to predict verbal memory decline after temporal lobe epilepsy surgery. *Epilepsia* 2008; 49: 1377-94.

Boisgontier H, Noblet V, Renard F, *et al.* Statistical detection of longitudinal changes between apparent diffusion coefficient images: application to multiple sclerosis. Med. Image Comput. Comput.-Assist. Interv. - MICCAI 2009, Springer, Berlin, Heidelberg, 2009: 959-66.

Bonelli SB, Powell R, Thompson PJ, *et al.* Hippocampal activation correlates with visual confrontation naming: fMRI findings in controls and patients with temporal lobe epilepsy. *Epilepsy Res* 2011; 95: 246-54.

Braakman HMH, van der Kruijs SJM, Vaessen MJ, et al. Microstructural and functional MRI studies of cognitive impairment in epilepsy. *Epilepsia* 2012; 53: 1690-9.

Catani M, Thiebaut de Schotten M. A diffusion tensor imaging tractography atlas for virtual in vivo dissections. *Cortex J Devoted Study Nerv Syst Behav* 2008; 44: 1105-32.

Concha L, Beaulieu C, Gross DW. Bilateral limbic diffusion abnormalities in unilateral temporal lobe epilepsy. *Ann Neurol* 2005; 57: 188-96.

Concha L, Livy DJ, Beaulieu C, *et al*. In vivo diffusion tensor imaging and histopathology of the fimbria-fornix in temporal lobe epilepsy. *J Neurosci* 2010; 30: 996-1002.

Crawford JR, Howell DC. Comparing an individual's test score against norms derived from small samples. *Clin Neuropsychol* 1998; 12: 482-6.

Crawford JR, Garthwaite PH. Investigation of the single case in neuropsychology: confidence limits on the abnormality of test scores and test score differences. *Neuropsychologia* 2002; 40: 1196-208.

Delouche A, Attyé A, Heck O, *et al*. Diffusion MRI: pitfalls, literature review and future directions of research in mild traumatic brain injury. *Eur J Radiol* 2016; 85: 25-30.

Diehl B, Busch RM, Duncan JS, *et al.* Abnormalities in diffusion tensor imaging of the uncinate fasciculus relate to reduced memory in temporal lobe epilepsy. *Epilepsia* 2008; 49: 1409-18.

Dinkelacker V, Dupont S, Samson S. The new approach to classification of focal epilepsies: epileptic discharge and disconnectivity in relation to cognition. *Epilepsy Behav* 2016; 64: 322-8.

Duffau H, Moritz-Gasser S, Mandonnet E. A re-examination of neural basis of language processing: proposal of a dynamic hodotopical model from data provided by brain stimulation mapping during picture naming. *Brain Lang* 2014; 131: 1-10.

Eliassen JC, Holland SK, Szaflarski JP. Compensatory brain activation for recognition memory in patients with medication-resistant epilepsy. *Epilepsy Behav* 2008; 13: 463-9.

Eliassen JC, Lamy M, Allendorfer JB, *et al.* Selective role for striatal and prefrontal regions in processing first trial feedback during single-trial associative learning. *Brain Res* 2012; 1458: 56-66. Engel J. *Seizures and Epilepsy*. Vol 83. Oxford University Press, 2013.

Golby AJ, Poldrack RA, Illes J, *et al*. Memory lateralization in medial temporal lobe epilepsy assessed by functional MRI. *Epilepsia* 2002; 43: 855-63.

Grabowski TJ, Damasio H, Tranel D, *et al*. A role for left temporal pole in the retrieval of words for unique entities. *Hum Brain Mapp* 2001; 13: 199-212.

Guo CC, Gorno-Tempini ML, Gesierich B, *et al*. Anterior temporal lobe degeneration produces widespread network-driven dysfunction. *Brain* 2013; 136: 2979-91.

Hamberger MJ. Cortical language mapping in epilepsy: a critical review. *Neuropsychol Rev* 2007; 17: 477-89.

Harroud A, Bouthillier A, Weil AG, *et al.* Temporal lobe epilepsy surgery failures: a review. *Epilepsy Res Treat* 2012; 2012: 1-10.

Hervé P-Y, Zago L, Petit L, *et al*. Revisiting human hemispheric specialization with neuroimaging. *Trends Cogn Sci* 2013; 17: 69-80.

Hirsiger S, Koppelmans V, Mérillat S, *et al.* Executive functions in healthy older adults are differentially related to macro-and microstructural white matter characteristics of the cerebral lobes. *Front Aging Neurosci* 2017; 9: 373.

Holland R, Lambon Ralph MA. The anterior temporal lobe semantic hub is a part of the language neural network: selective disruption of irregular past tense verbs by rTMS. *Cereb Cortex* 2010; 20: 2771-5.

Jaimes-Bautista AG, Rodríguez-Camacho M, Martínez-Juárez IE, *et al.* Semantic processing impairment in patients with temporal lobe epilepsy. *Epilepsy Res Treat* 2015; 2015: 1-8.

James JS, Kumari SR, Sreedharan RM, *et al.* Analyzing functional, structural, and anatomical correlation of hemispheric language lateralization in healthy subjects using functional MRI, diffusion tensor imaging, and voxel-based morphometry. *Neurol India* 2015; 63: 49.

Jiruska P, De Curtis M. Modern Concepts of Focal Epileptic Networks. Elsevier, 2014.

Keller SS, Schoene-Bake J-C, Gerdes JS, *et al.* Concomitant fractional anisotropy and volumetric abnormalities in temporal lobe epilepsy: cross-sectional evidence for progressive neurologic injury. *PloS One* 2012; 7: e46791.

Kramer MA, Cash SS. Epilepsy as a disorder of cortical network organization. *Neuroscientist* 2012; 18: 360-72.

Kucukboyaci N, Kemmotsu N, Leyden K, et al. Integration of multimodal MRI data via PCA to explain language performance. *NeuroImage Clin* 2014; 5: 197-207.

Labudda K, Mertens M, Janszky J, *et al.* Atypical language lateralisation associated with right fronto-temporal grey matter increases: a combined fMRI and VBM study in left-sided mesial temporal lobe epilepsy patients. *Neuroimage* 2012; 59: 728-37.

Lehéricy S, Cohen L, Bazin B, *et al*. Functional MR evaluation of temporal and frontal language dominance compared with the Wada test. *Neurology* 2000; 54: 1625-33.

Levitan S, Reggia JA. A computational model of lateralization and asymmetries in cortical maps. *Neural Comput* 2000; 12: 2037-62.

Madden DJ, Bennett IJ, Song AW. Cerebral white matter integrity and cognitive aging: contributions from diffusion tensor imaging. *Neuropsychol Rev* 2009; 19: 415.

Mazoyer B, Zago L, Jobard G, *et al.* Gaussian mixture modeling of hemispheric lateralization for language in a large sample of healthy individuals balanced for handedness. *PLoS One* 2014; 9: e101165.

McDonald CR, Ahmadi ME, Hagler D, *et al*. Diffusion tensor imaging correlates of memory and language impairments in temporal lobe epilepsy. *Neurology* 2008; 71: 1869-76.

Mesulam M-M. *Principles of Behavioral and Cognitive Neurology*. Oxford University Press, 2000.

Mori S, Wakana S, Zijl PCM van, Nagae-Poetscher LM. *MRI* Atlas of Human White Matter. Elsevier, 2005.

Mosca C, Zoubrinetzy R, Baciu M, et al. Rehabilitation of verbal memory by means of preserved nonverbal memory abilities after epilepsy surgery. *Epilepsy Behav Case Rep* 2014; 2: 167-73.

Oertel-Knöchel V, Reinke B, Alves G, *et al.* Frontal white matter alterations are associated with executive cognitive function in euthymic bipolar patients. *J Affect Disord* 2014; 155: 223-33.

Oldfield RC. The assessment and analysis of handedness: The Edinburgh inventory. *Neuropsychologia* 1971:97-113.

Olofsson JK, Rogalski E, Harrison T, *et al*. A cortical pathway to olfactory naming: evidence from primary progressive aphasia. *Brain* 2013; 136: 1245-59.

Perrone-Bertolotti M, Girard C, Cousin E, *et al.* NEREC, an effective brain mapping protocol for combined language and long-term memory functions. *Epilepsy Behav* 2015; 53: 140-8.

Powell HR, Parker GJ, Alexander DC, *et al*. Abnormalities of language networks in temporal lobe epilepsy. *Neuroimage* 2007; 36: 209-21.

Richardson MP, Strange BA, Thompson PJ, *et al*. Pre-operative verbal memory fMRI predicts post-operative memory decline after left temporal lobe resection. *Brain* 2004; 127: 2419-26.

Riley JD, Franklin DL, Choi V, *et al*. Altered white matter integrity in temporal lobe epilepsy: association with cognitive and clinical profiles. *Epilepsia* 2010; 51: 536-45.

Rodríguez-Cruces R, Concha L. White matter in temporal lobe epilepsy: clinico-pathological correlates of water diffusion abnormalities. *Quant Imaging Med Surg* 2015; 5: 264.

Roger E, Petit L, Perrone-Bertolotti M, *et al*. The link between structural connectivity and neurocognition illustrated by focal epilepsy. *Epileptic Disord* 2018; 20(2): 88-98.

Seghier ML. Laterality index in functional MRI: methodological issues. *Magn Reson Imaging* 2008; 26: 594-601.

Shao Z, Janse E, Visser K, *et al.* What do verbal fluency tasks measure? Predictors of verbal fluency performance in older adults. *Front Psychol* 2014; 5.

Simons JS, Spiers HJ. Prefrontal and medial temporal lobe interactions in long-term memory. *Nat Rev Neurosci* 2003; 4: 637-48.

Smith SM, Jenkinson M, Woolrich MW, *et al.* Advances in functional and structural MR image analysis and implementation as FSL. *Neuroimage* 2004; 23: S208-19.

Stam CJ, van Straaten ECW. The organization of physiological brain networks. *Clin Neurophysiol* 2012; 123: 1067-87.

Szaflarski JP, Rajagopal A, Altaye M, *et al*. Left-handedness and language lateralization in children. *Brain Res* 2012; 1433: 85-97.

Tran TM. Rééducation des troubles de la production lexicale. In: Mazaux J-M, Pradat-Diehl & Brun V. *Aphasie et Aphasiques*. Masson: Issy-les-Moulineaux, 2007; 205-215.

Tzourio-Mazoyer N, Perrone-Bertolotti M, Jobard G, *et al.* Multi-factorial modulation of hemispheric specialization and plasticity for language in healthy and pathological conditions: a review. *Cortex J Devoted Study Nerv Syst Behav* 2017; 86: 314-39. van Eijsden P, Otte WM, Saskia van der Hel W, *et al.* In vivo diffusion tensor imaging and ex vivo histologic characterization of white matter pathology in a post-status epilepticus model of temporal lobe epilepsy. *Epilepsia* 2011;52: 841-5.

van der Knaap LJ, van der Ham IJ. How does the corpus callosum mediate interhemispheric transfer? A review. *Behav Brain Res* 2011; 223: 211-21.

Wilke M, Lidzba K. LI-tool: a new toolbox to assess lateralization in functional MR-data. *J Neurosci Methods* 2007; 163: 128-36.

Woolrich MW, Jbabdi S, Patenaude B, *et al.* Bayesian analysis of neuroimaging data in FSL. *Neuroimage* 2009;45: S173-86.

Zheng Z, Shemmassian S, Wijekoon C, *et al.* DTI correlates of distinct cognitive impairments in Parkinson's disease: DTI measures of cognitive impairment in PD. *Hum Brain Mapp* 2014; 35: 1325-33.



(1) Is focal epilepsy only a cortical pathology (*i.e.* of the cortex)?

(2) What are the main types of functional reorganizations that could be observed in patients with drug-resistant temporal lobe epilepsy?

(3) Is anatomical connectivity an important factor to explain cognitive impairment in patients?

Note: Reading the manuscript provides an answer to all questions. Correct answers may be accessed on the website, www.epilepticdisorders.com, under the section "The EpiCentre".