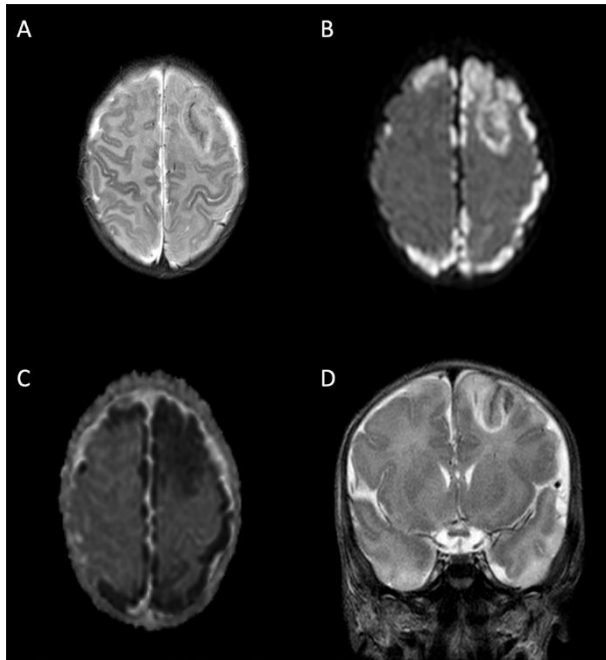




Supplementary figure 1.

(A) Axial-T2 weighted, (B) axial DWI, (C) axial ADC, (D) coronal-T2 weighted sequences of brain MRI at the onset of status epilepticus.