**2.** Fukai K, Ishii M, Kadoya A, Hamada T, Wakamatsu K, Ito S. Nevus depigmentosus systematicus with partial yellow scalp hair due to selective suppression of eumelanogenesis. *Pediatr Dermatol* 1993; 10: 205-8.

**3.** Oiso N, Nomi N, Fukai K, *et al*. Nevus depigmentosus with pale skin, yellow-brown hair and a light brown iris. *Eur J Dermatol* 2014; 24: 406-7.

**4.** Oiso N, Wakamatsu K, Kawada A. Scalp nevus depigmentosus with dermoscopy-detectable diverse hair colour. *Eur J Dermatol* 2016; 26: 622-3.

**5.** Ito S, Nakanishi Y, Valenzuela RK, *et al.* Usefulness of alkaline hydrogen peroxide oxidation to analyze eumelanin and pheomelanin in various tissue samples: application to chemical analysis of human hair melanins. *Pigment Cell Melanoma Res* 2011; 24: 605-13.

**6.** Del Bino S, Ito S, Sok J, *et al*. Chemical analysis of constitutive pigmentation of human epidermis reveals constant eumelanin to pheomelanin ratio. *Pigment Cell Melanoma Res* 2015; 28: 707-17.

doi:10.1684/ejd.2017.3193

## A case of severe pityriasis rubra pilaris with a dramatic response to apremilast

Pityriasis rubra pilaris (PRP) is characterized by hyperkeratotic follicular papules and widespread erythema with areas of spared skin, which may evolve towards erythroderma with palmoplantar keratoderma. Whereas the disease may spontaneously heal, many patients experience long periods during which the condition is disabling. Treatments used for psoriasis are given with variable results. Apremilast, a phosphodiesterase 4 (PDE4) inhibitor, which increases cyclic adenosine monophosphate levels leading to suppression of tumour necrosis factor (TNF) alpha production [1], has recently been available for moderate-to-severe psoriasis. We report a case of refractory PRP successfully treated with apremilast.

A 47-year-old, overweight man presented with a one-month history of PRP, without arthritis (*figure 1A, B, E*). He first received ointments, then acitretin at 25 mg/day, with progressive rise to 40 mg, associated with UVB. Seven months later, the disease was not controlled, and erythema spread with severe palmoplantar keratoderma and dystrophy of

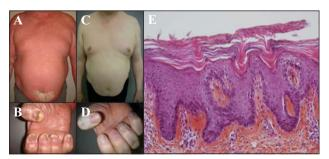

**Figure 1. A, B)** Clinical appearance of the patient at initial consultation. **C, D)** Seven months later, while still under apremilast 30 mg twice daily, complete remission was maintained. **E)** Biopsy showing hyperkeratosis forming a checkerboard pattern, follicular plug and lymphocytic perivascular infiltration (HEX  $\times 10$ ).

all 20 nails (*figure 1A, B*). As a second line, methotrexate was excluded due to the possibility of liver toxicity in overweight men, and in November 2016, oral apremilast was started at a dose of 10 mg/day and was raised over five days to the recommended maintenance dose of 30 mg, twice daily. One month later, there was a significant improvement in erythema with a dramatic response regarding keratoderma and nails. Complete healing was obtained after two months, and in June 2017, seven months later, while still under apremilast 30 mg twice daily, complete remission was maintained (*figure 1C, D*). Treatment was well tolerated without side effects.

PRP is rare, no large trials have been performed, and treatments are empirical, in contrast to psoriasis [2, 3]. In a recent series of 50 patients with PRP, 64% received retinoids, 42% methotrexate, and 20% TNF blockers, resulting in a favourable outcome in 59%, 52%, and 40%, respectively [4].

Phosphodiesterases are enzymes that hydrolyse and degrade cyclic adenosine monophosphate (cAMP), leading to an increase in cellular synthesis. One of these, PDE4, regulates immune and inflammatory processes through the control of intracellular cAMP levels, protein kinase A pathways, and TNF production. This mechanism accounts for the therapeutic effect by inhibitors of PDE4, such as apremilast, on psoriasis and, in theory, other skin inflammatory diseases. The orally available form of apremilast has a few, transient, mild-to-moderate side effects, mainly gastrointestinal symptoms and headaches [5]. No biological toxicity has been reported to date. Our patient dramatically responded to apremilast with maintenance of response over a long period. In PRP, spontaneous periods of remission may occur. However, in our case, disease improvement started within a few days after apremilast introduction, despite a worsening of disease over six months previously using different treatments.

Only one case of remission of PRP under apremilast has been previously reported [6], this was a 70-year-old man with PRP resistant to acitretin, methotrexate, cyclosporine, and infliximab. As in our patient, PRP healing started four weeks after apremilast was initiated and complete remission was obtained after eight months. In this case and in ours, the rapid improvement after treatment introduction strongly argues in favour of a therapeutic role for apremilast. Clearly, no consensus presently exists regarding the duration of apremilast intake. In our case, we decided to continue apremilast treatment for six additional months, mainly because the patient feared the occurrence of a relapse.

Based on our case and the previously reported case, it is not possible to draw any definitive conclusions concerning the use of apremilast for PRP, and a prospective controlled trial is mandatory. Moreover, there is no reliable efficient treatment for PRP, and some treatments, such as methotrexate, may lead to severe toxicity, while others, as TNF blockers, are very expensive, and none are legally authorized as a treatment for PRP. Based on these two clinical cases, the observations suggest that oral apremilast, which does not require pre or per treatment investigations and is associated with few contraindications and low toxicity, should be considered as an option for PRP treatment. ■

**Disclosure.** *Financial support: none. Conflict of interest: none.* 

<sup>1</sup> Department of Dermatology, <sup>2</sup> Department of Pathology, University Clermont-Auvergne, CHU Clermont-Ferrand, Clermont-Ferrand, France <lpellonnet@chuclermontferrand.fr>

## Lucie PELLONNET<sup>1</sup> Fanny BELTZUNG<sup>2</sup> Frédéric FRANCK<sup>2</sup> Jacques ROUANET<sup>1</sup> Michel D'INCAN<sup>1</sup>

**1.** Palfreeman AC, McNamee KE, McCann FE. New developments in the management of psoriasis and psoriatic arthritis: a focus on apremilast. *Drug Des Dev Ther* 2013;7:201-10.

**2.** Klein A, Landthaler M, Karrer S. Pityriasis rubra pilaris: a review of diagnosis and treatment. *Am J Clin Dermatol* 2010; 11: 157-70.

**3.** Eastham AB, Femia AN, Qureshi A, Vleugels RA. Treatment options for pityriasis rubra pilaris including biologic agents: a retrospective analysis from an academic medical center. *JAMA Dermatol* 2014; 150: 92-4.

**4.** Ross NA, Chung HJ, Li Q, Andrews JP, Keller MS, Uitto J. Epidemiologic, clinicopathologic, diagnostic, and management challenges of pityriasis rubra pilaris: a case series of 100 patients. *JAMA Dermatol* 2016; 152: 670-5.

**5.** Crowley J, Thaci D, Joly P, *et al.* Long-term safety and tolerability of apremilast in patients with psoriasis: pooled safety analysis for  $\geq 156$  weeks from 2 phase 3, randomized, controlled trials (ESTEEM 1 and 2). J Am Acad Dermatol 2017; 77: 310-7.

**6.** Krase IZ, Cavanaugh K, Curiel-Lewandrowski C. Treatment of refractory pityriasis rubra pilaris with novel phosphodiesterase 4 (PDE4) inhibitor apremilast. *JAMA Dermatol* 2016;152: 348-50.

doi:10.1684/ejd.2017.3187

## Third-line pembrolizumab-induced immune-related interstitial pneumonitis after ipilimumab and nivolumab failure

Pembrolizumab is a humanized monoclonal antibody that blocks programmed cell death 1 (PD-1) and results in continuous T-cell activation [1]. However, this T-cell activation is not tumour-specific and causes immune-related adverse events (irAEs) [2]. Here, we report a patient who developed autoimmune interstitial pneumonitis (IP) induced by pembrolizumab as the third-line treatment after nivolumab and ipilimumab failure.

A 44-year-old man was admitted to our hospital because of progressive dyspnoea and a dry cough, three weeks after receiving his first dose of pembrolizumab. Three years previously, he was diagnosed with metastatic malignant melanoma in the retroperitoneal cavity, and nivolumab was initiated. Although he achieved a partial response with only minor irAEs, the tumour became resistant to nivolumab and new metastases developed in the pancreas, extraocular muscle, and lung. Therefore, 28 months after the first nivolumab administration (3 mg/kg, with a total of 51 injections), he was switched to ipilimumab. Ten days after the second ipilimumab administration, the treatment had to be stopped because the patient developed Grade 3 irAEs (hepatitis and colitis), for which he was given 1 mg/kg prednisolone. Three months later, after complete termination of the prednisolone treatment, pembrolizumab was started. Although the patient had no serious adverse events during the 28 months of nivolumab treat-

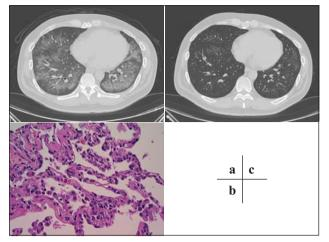

Figure 1. A) Bilateral disseminated consolidations with ground-glass opacities. B) Lymphocytic and eosinophilic infiltration in thickened alveolar septa (hematoxylin-eosin staining;  $\times 400$ ). C) Scant consolidations after treatment.

ment, he developed dyspnoea three weeks after the first pembrolizumab administration. He was afebrile and his blood pressure was normal, but his oxygen saturation had dropped to 92%. Physical examination revealed bilateral crackles in the lower lobe and laboratory tests showed elevated white blood cell count (8,200 cells/ $\mu$ L), lactate dehydrogenase (373 U/L), C-reactive protein (1.03 mg/L), and KL-6 (4,412 U/mL). A chest X-ray revealed bilateral reticular opacities in the lower lobe. Computed tomography showed ground-glass and reticular opacities, as well as consolidations in both lungs with a multifocal distribution, prominent in the lower lobes (figure 1A). Pulmonary function tests showed a restrictive ventilatory defect, and oxygen desaturation, measured by pulse oximetry, was 82% after a six-minute walk. The bronchoalveolar lavage fluid (BALF) contained  $2.7 \times 10^5$  cells/ml with 52.2% lymphocytes (CD4/CD8 ratio of 0.4), 33.3% eosinophils, and 3.5% neutrophils. A transbronchial lung biopsy demonstrated thickening of the alveolar septa, associated with lymphocytic and eosinophilic infiltration (figure 1B). On the basis of these findings, we diagnosed the patient with immunerelated IP (a non-specific interstitial pneumonia pattern) caused by pembrolizumab. The patient received 1 g of methylprednisolone for three days, followed by oral prednisolone at 0.7 mg/kg, and the consolidation resolved within a week (figure 1C). Prednisolone was gradually tapered with no recurrence of pneumonitis. The patient developed new subcutaneous metastases during the IP therapy, suggesting that pembrolizumab had no antitumor effect.

Pembrolizumab can induce various kinds of irAEs, including IP [2]. Clinically, IP is characterized by cough, acute dyspnoea, and sputum production [3-5], however, IP may be asymptomatic [3]. Risk factors for pneumonitis caused by PD-1 inhibitors are reported to be pulmonary lesions and combination therapy with ipilimumab, but no significant differences between nivolumab and pembrolizumab have been identified [6]. PD-1 inhibitor-induced pneumonitis exhibits a pattern similar to that of interstitial lung disease, with radiological findings of organizing pneumonia and the pattern of non-specific IP [3]. Treatment requires drug discontinuation and oral steroid treatment (0.5 to 2.0 mg/kg)